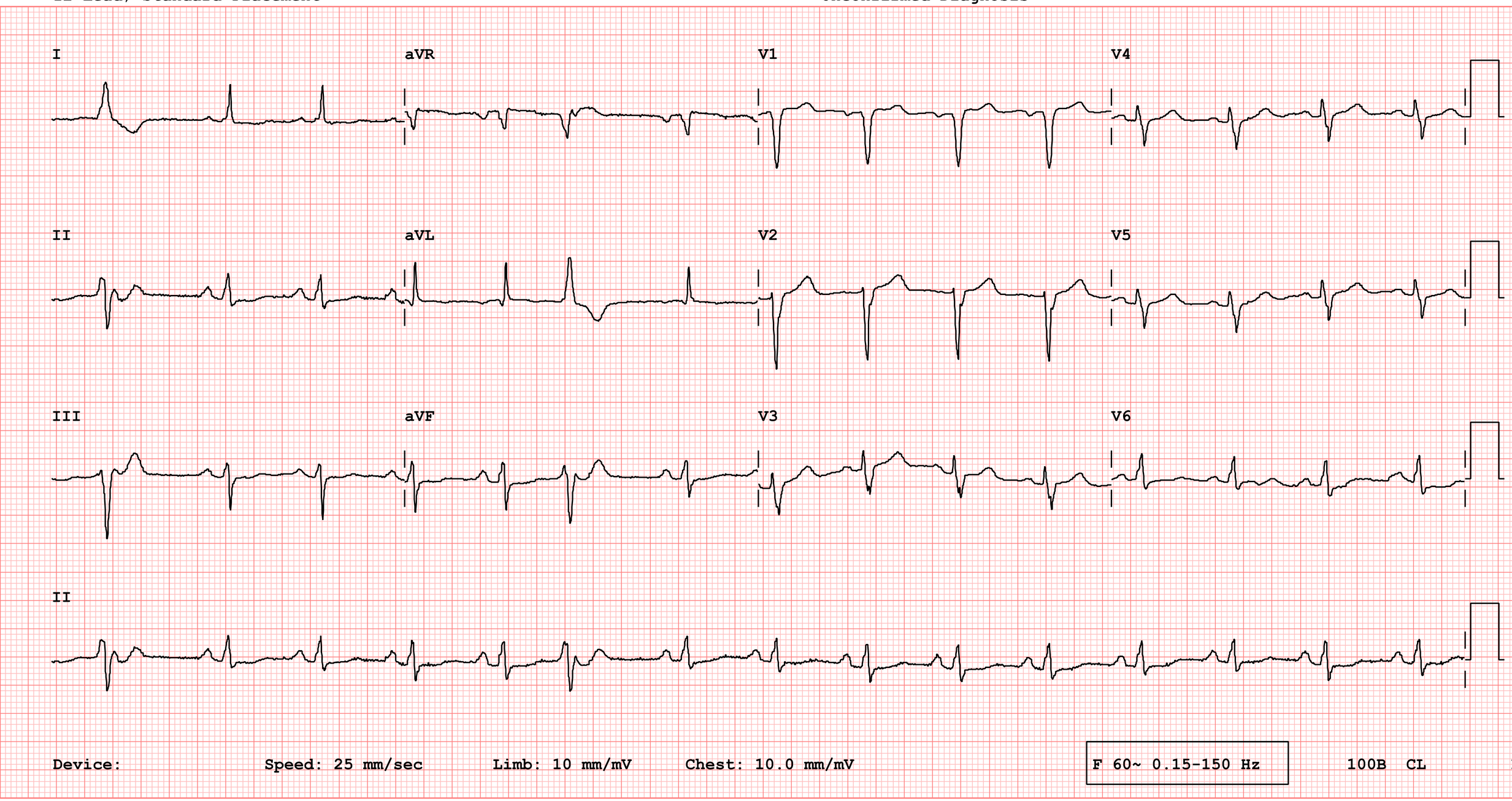
DASARI BHASKAR 15/07/2022 17:04:05

76 Years Male SRINIVASA HEART CENTRE,HNK,WGL.

Rate	92	. SINUS RHYTHM.....normal P axis, V-rate 50- 99
RR	652	. MULTIPLE VENTRICULAR PREMATURE COMPLEXES.....V complexes w/ short R-R intervls
PR	161	. ABNORMAL R-WAVE PROGRESSION, LATE TRANSITION.....QRS area<0 in V5/V6
QRSD	103	. NONSPECIFIC T ABNORMALITIES, LATERAL LEADS.....T <-0.10mV, I aVL V5 V6
QT	357	
QTcB	442	
QTcF	412	
--AXIS--		
P	69	
QRS	12	
T	132	

- ABNORMAL ECG -

12 Lead; Standard Placement Unconfirmed Diagnosis



Device: Speed: 25 mm/sec Limb: 10 mm/mV Chest: 10.0 mm/mV F 60~ 0.15-150 Hz 100B CL P?